

FIG. 1A

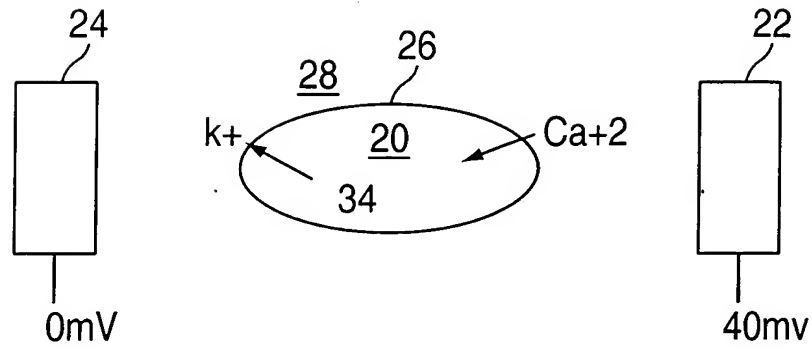

FIG. 1B

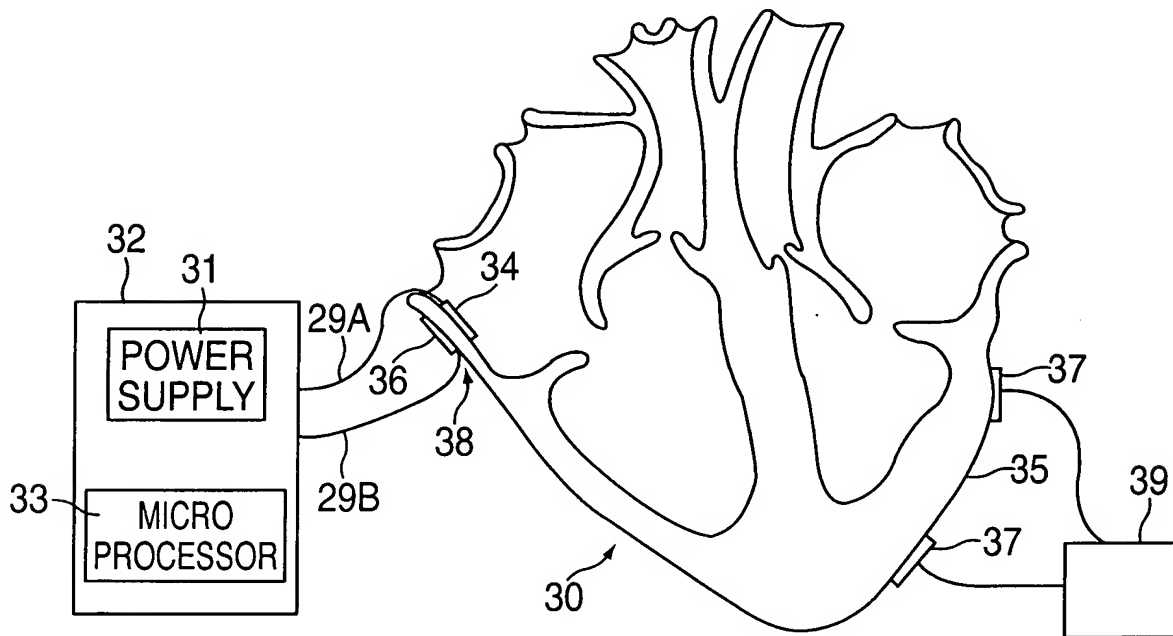

FIG. 2

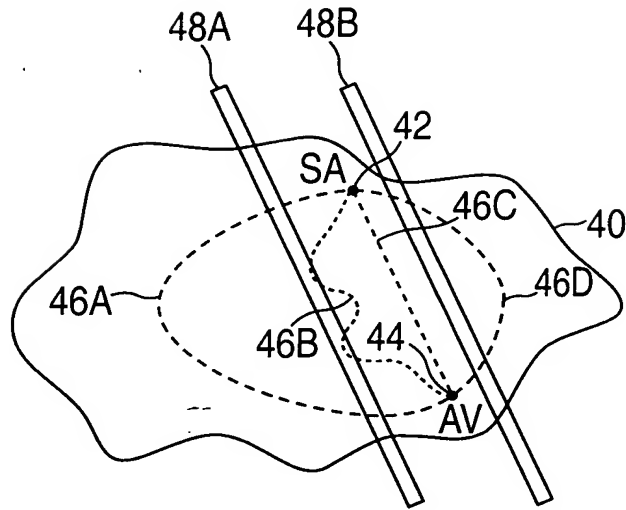

FIG. 3

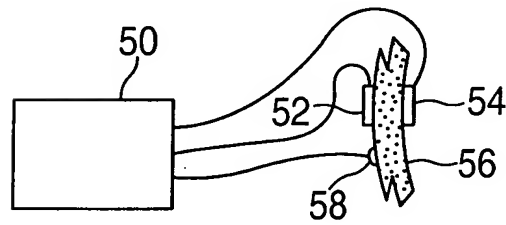

FIG. 4A

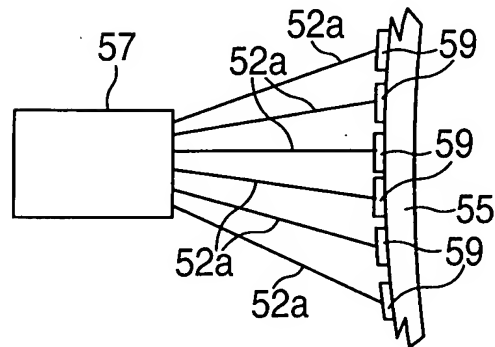

FIG. 4B

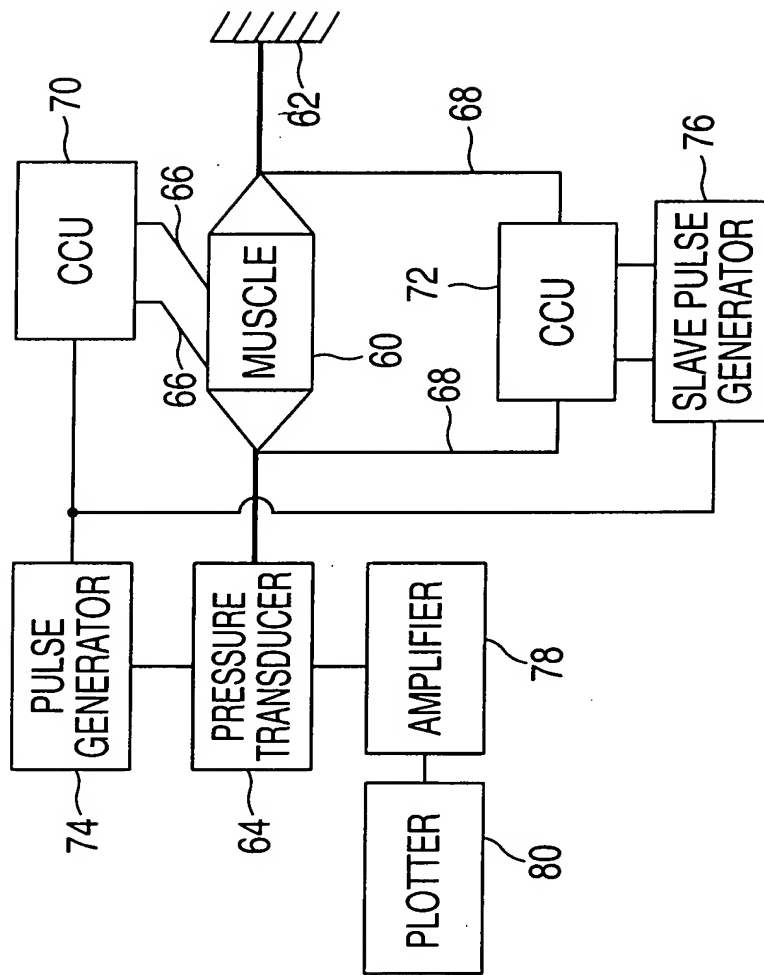

FIG. 5

5/25

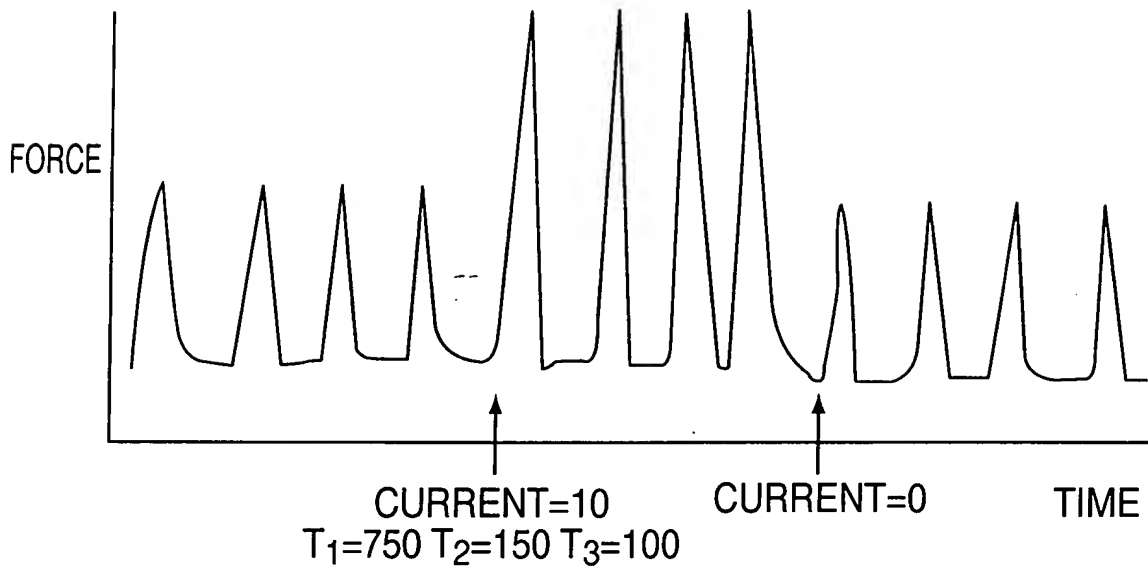

FIG. 6A

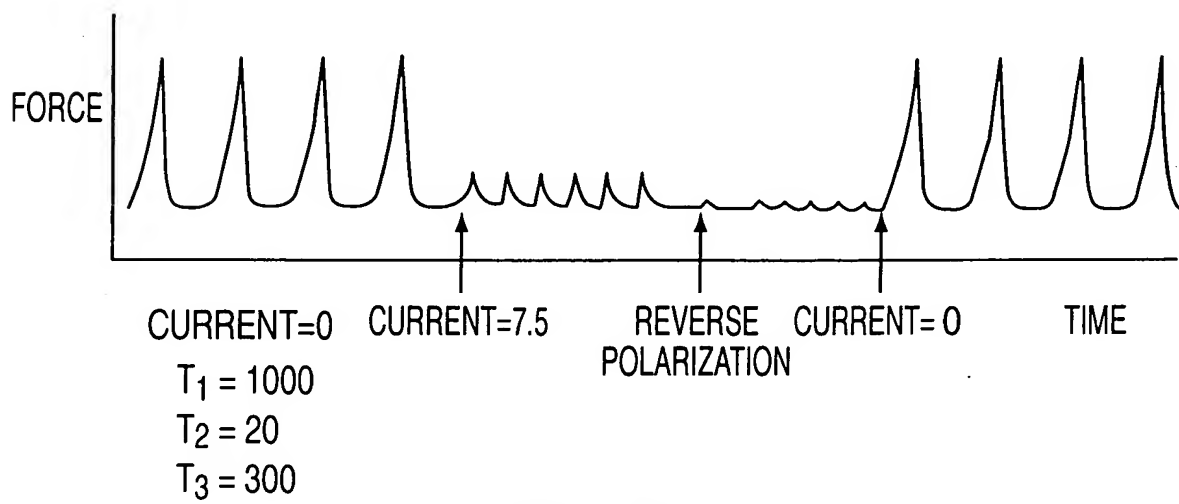

FIG. 6B

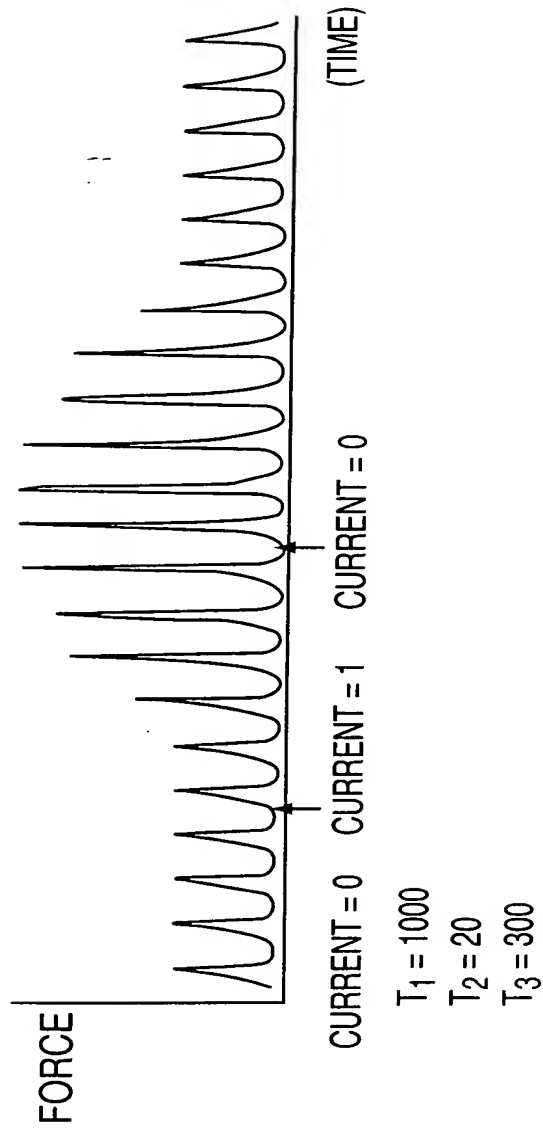

FIG. 6C

7/25

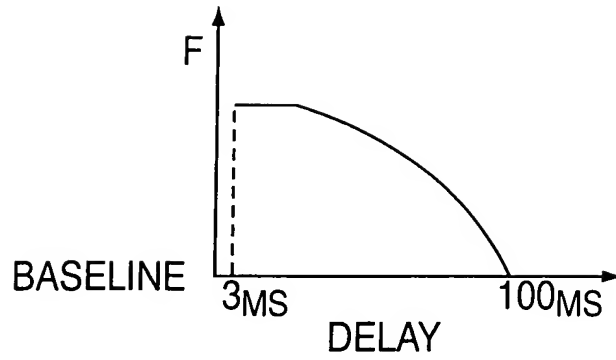

FIG. 7A

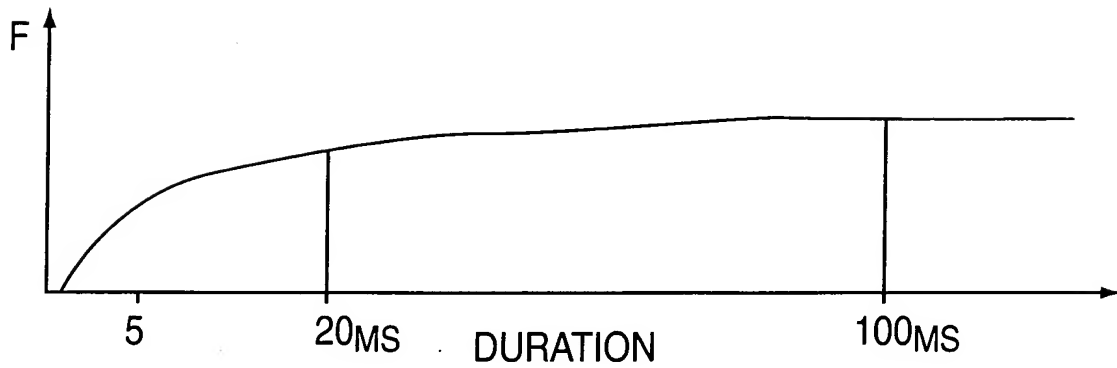

FIG. 7B

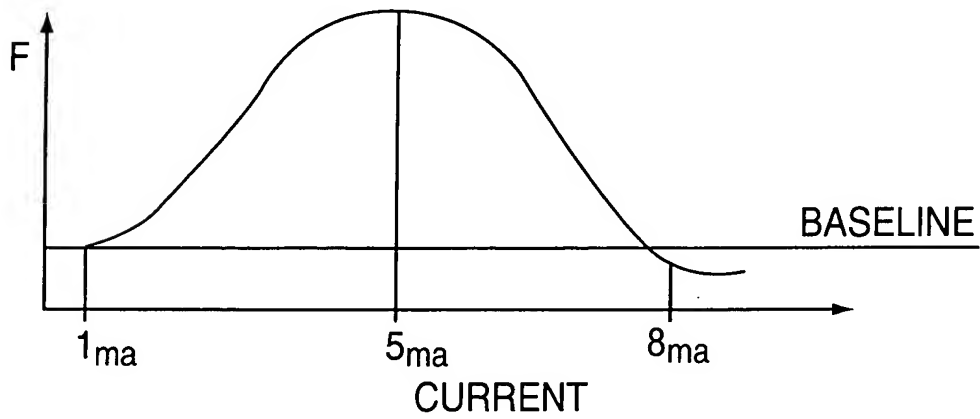

FIG. 7C

RECEIVED

8/25

EFFECT ON PULSE RATE

RIGHT ATRIUM MUSCLE

FIG. 8A

9/25

L.V. PAPILLARY MUSCLE



R.V. PAPILLARY MUSCLE



L.V. MYOCARDIUM

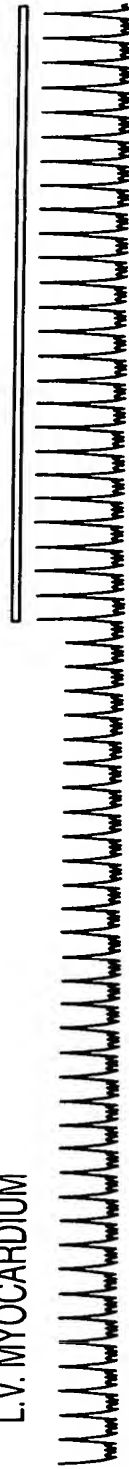

FIG. 8B

10/25

FIG. 9

11/25

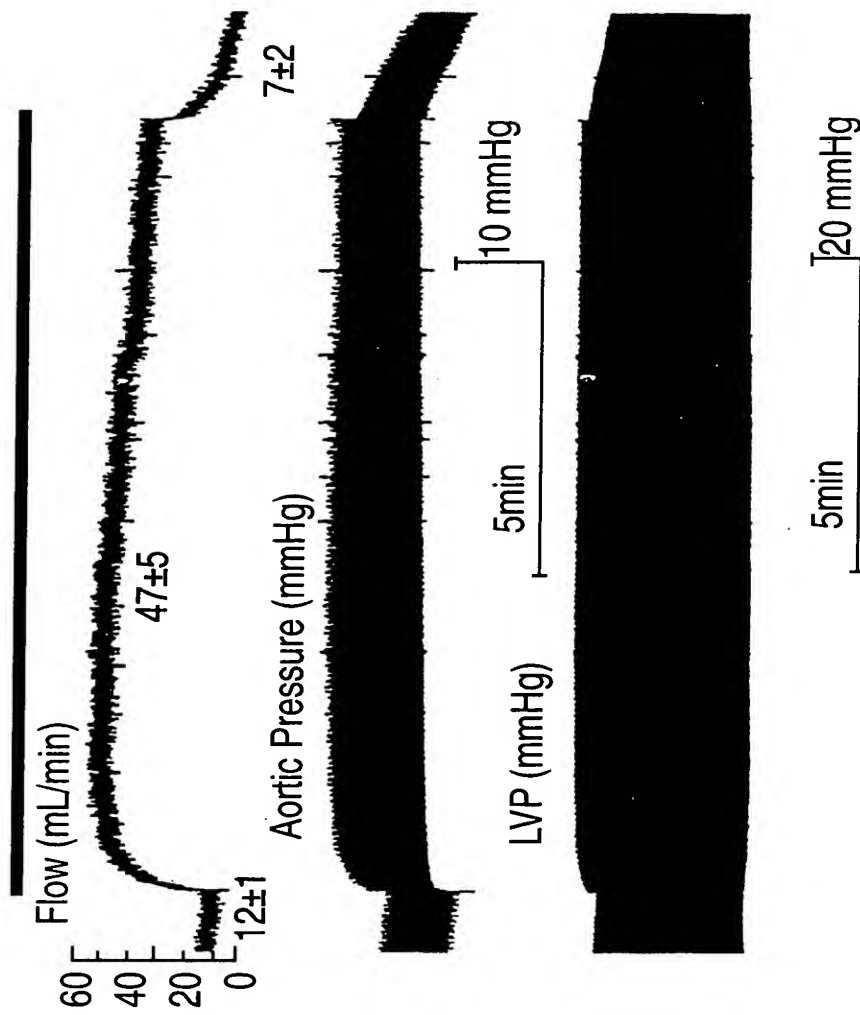

FIG. 10

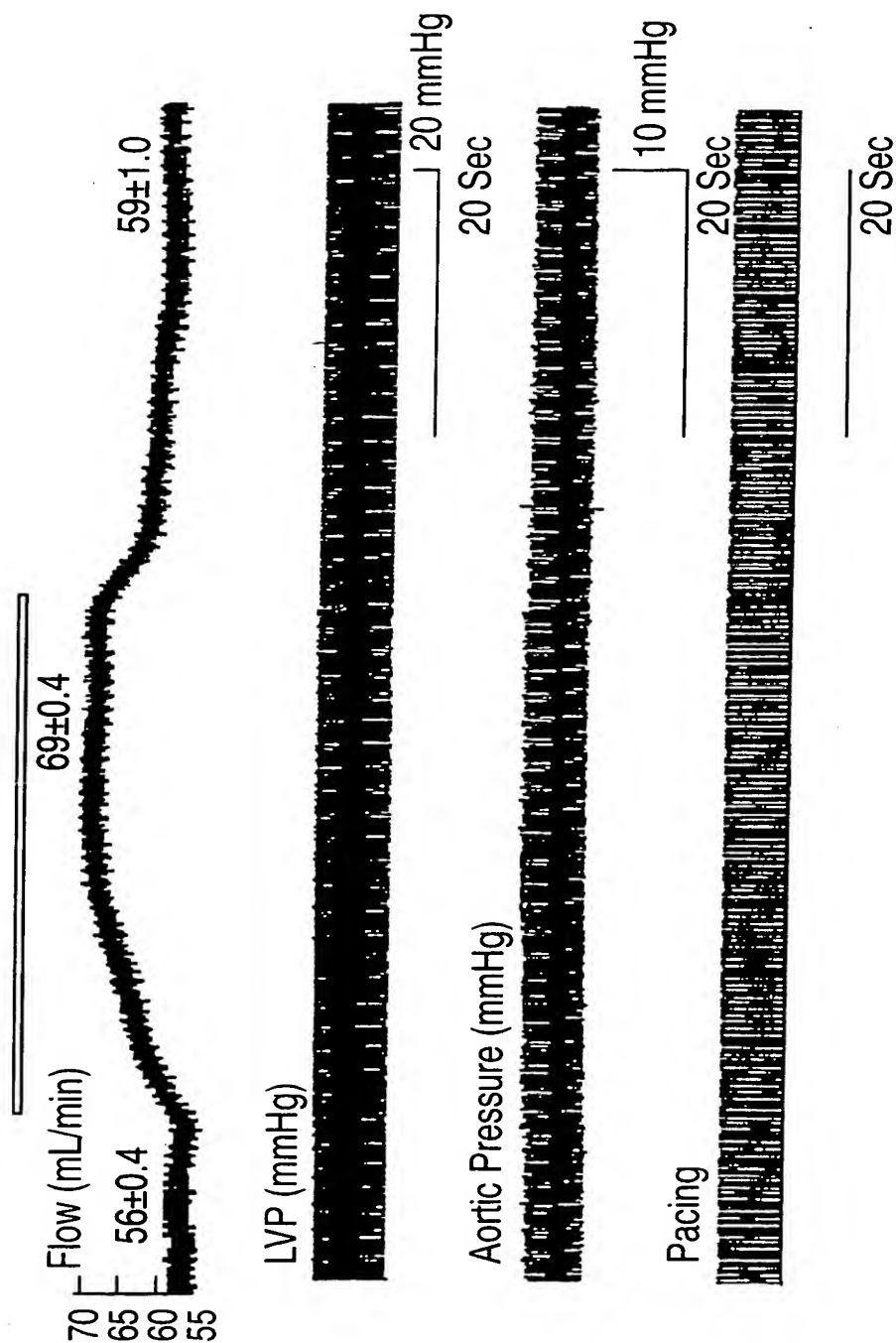

FIG. 11

13/25

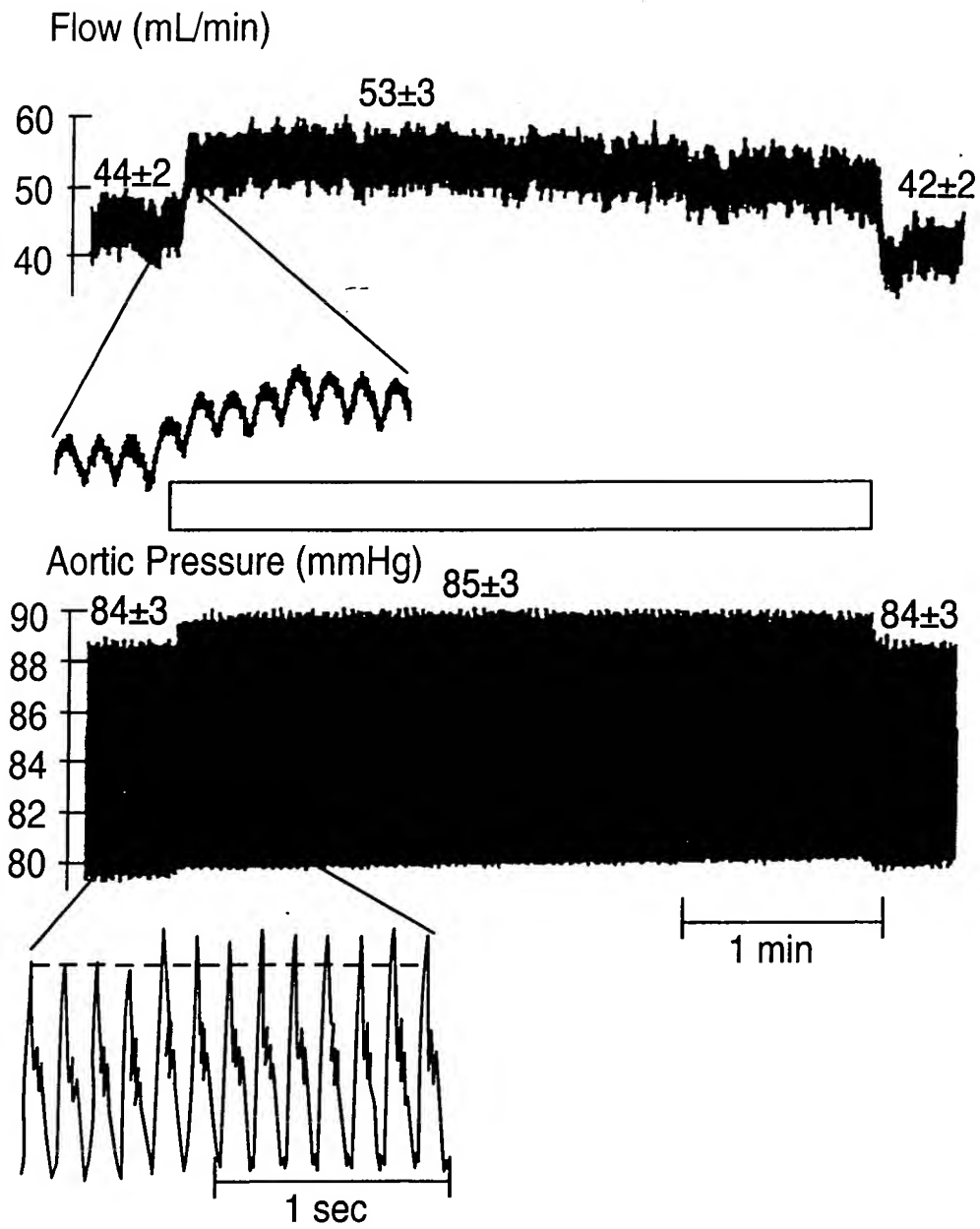

FIG. 12

14/25

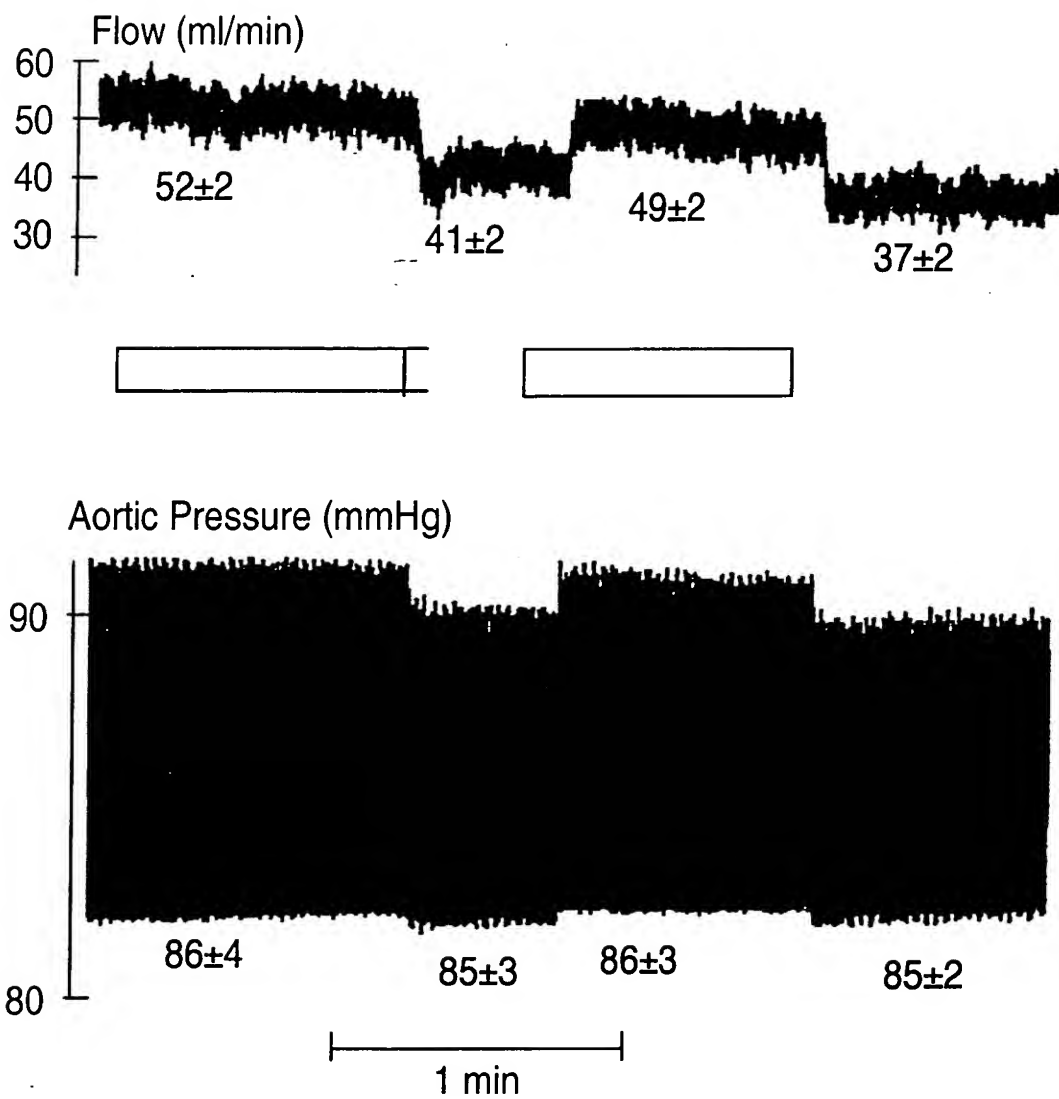

FIG. 13

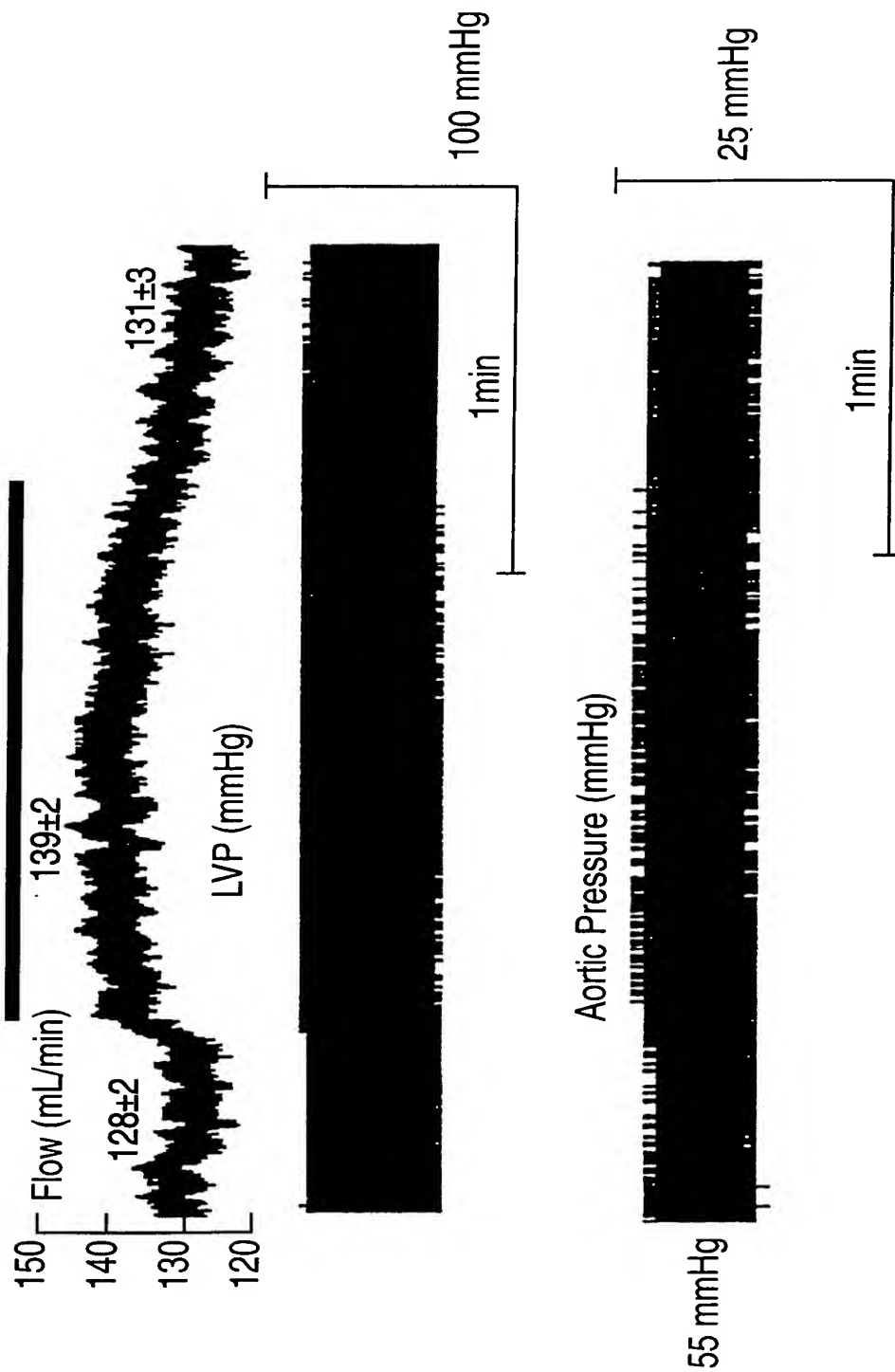

FIG. 14

FIG. 15



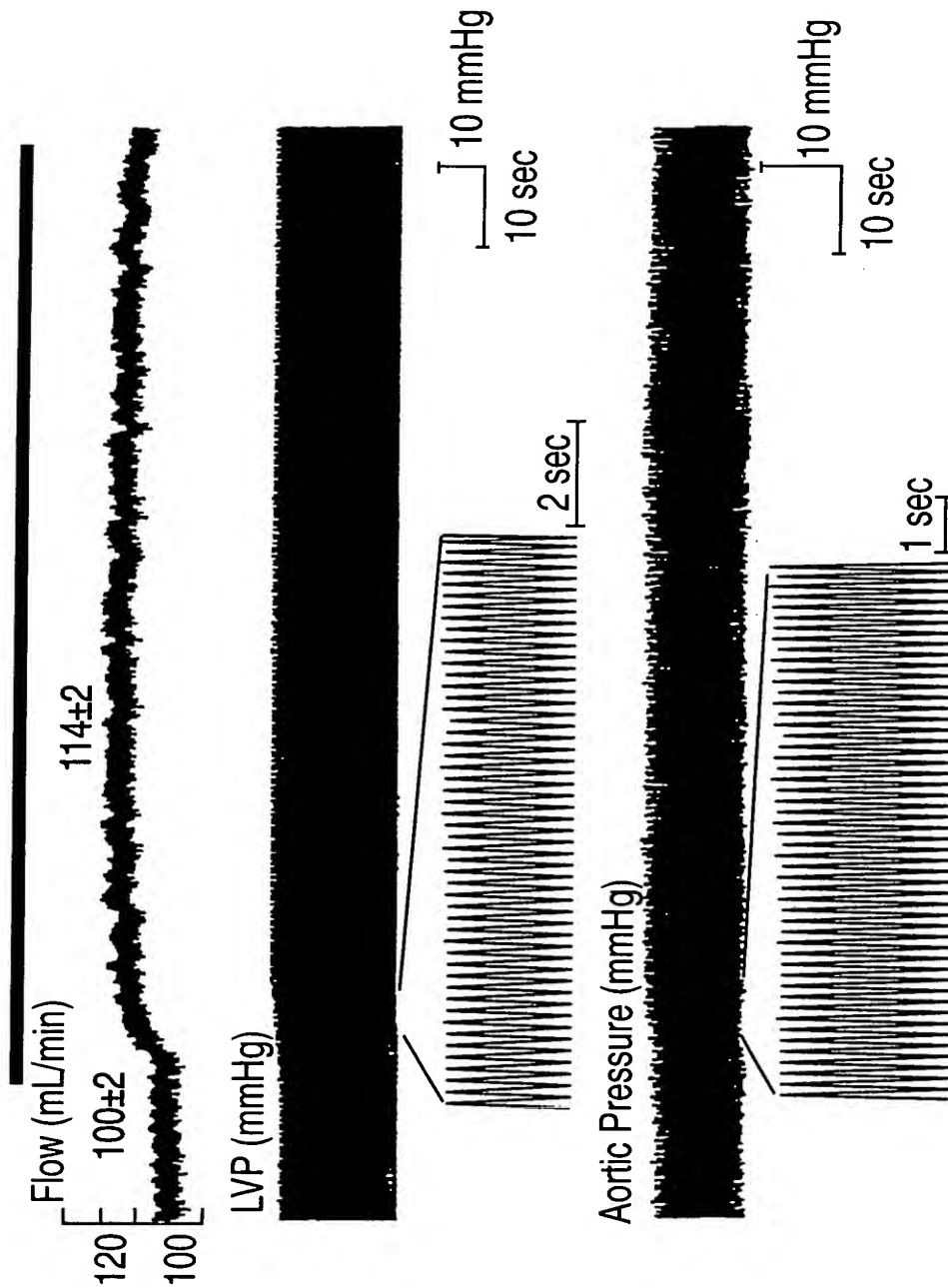

FIG. 16



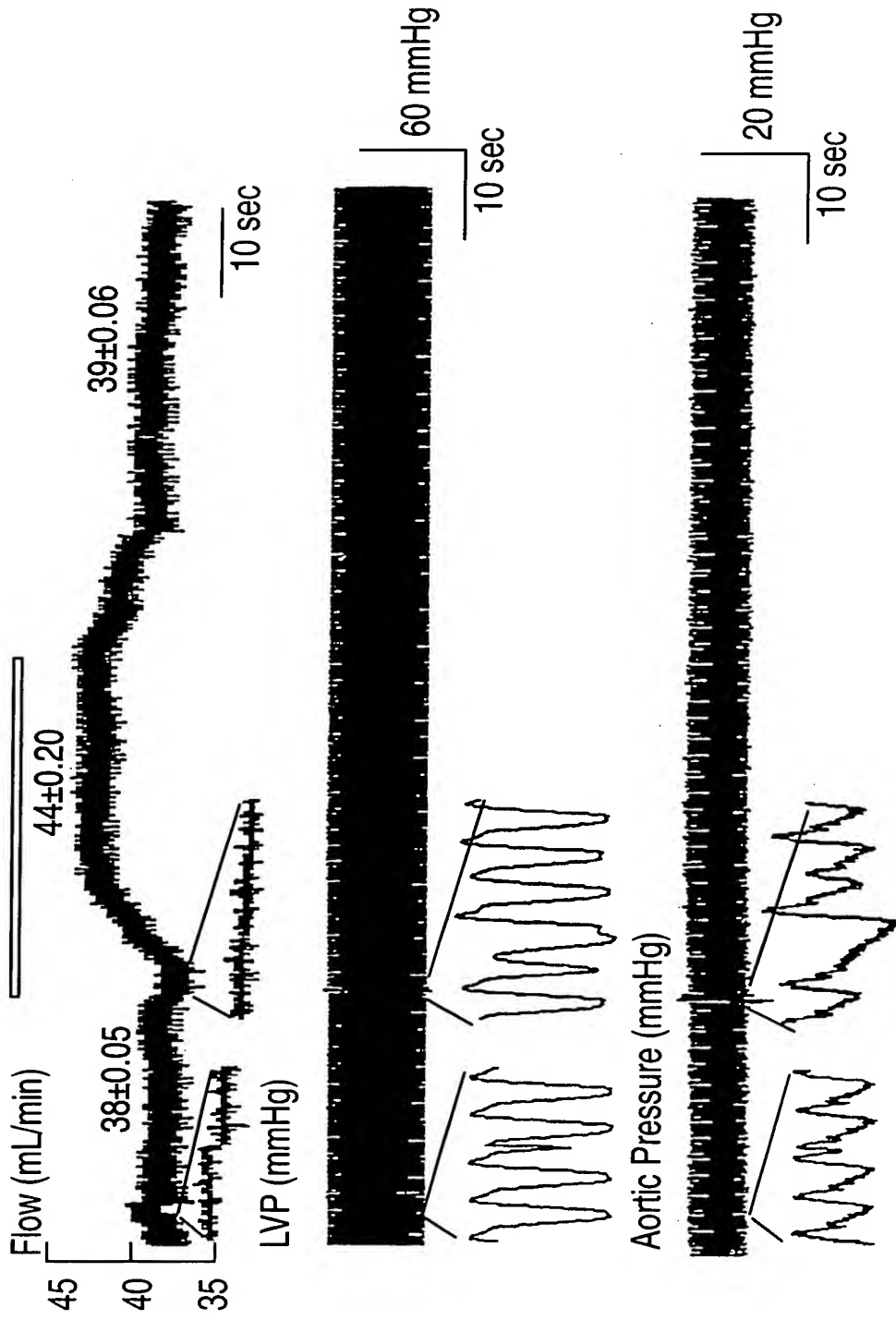

FIG. 18A

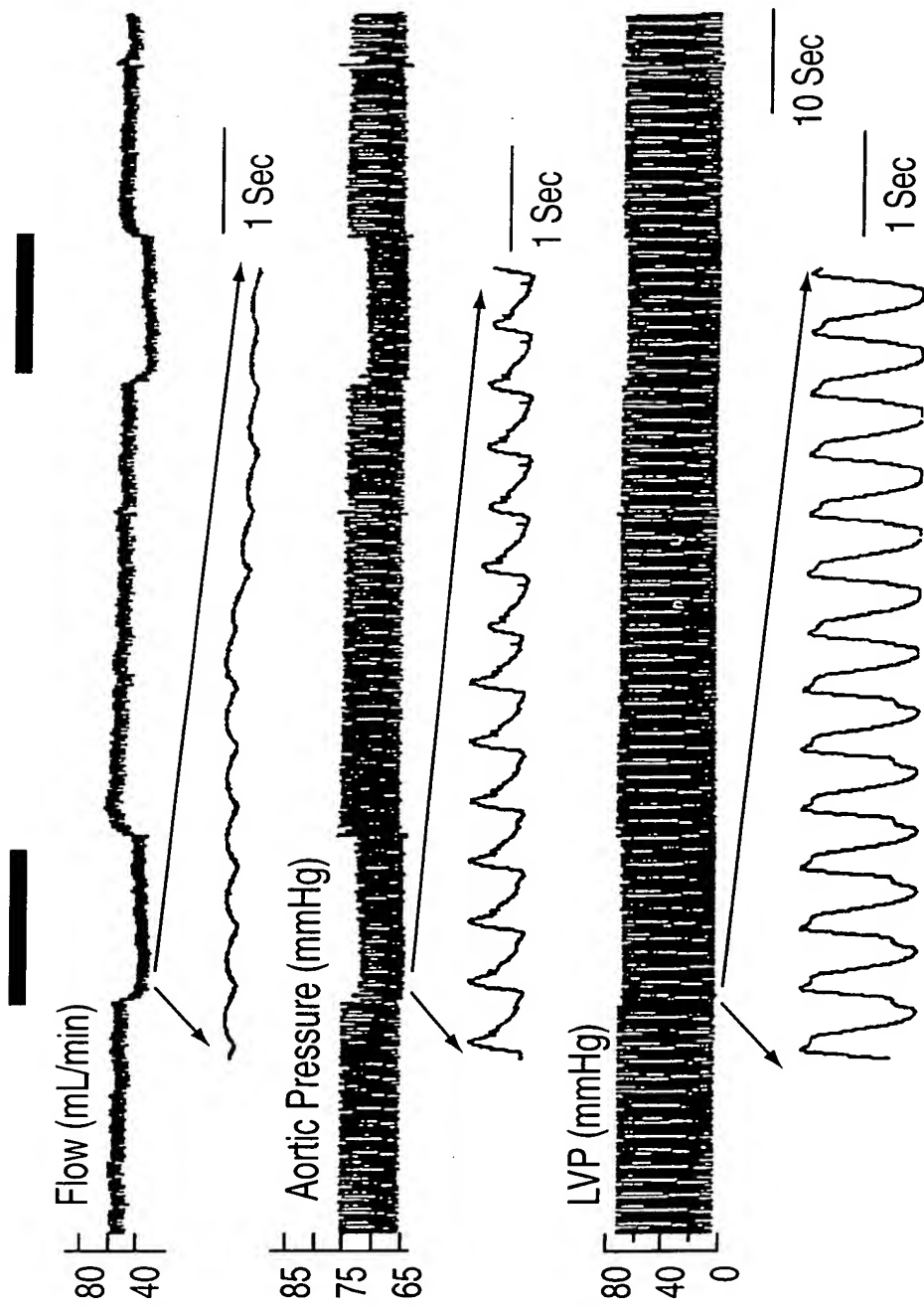

FIG. 18B

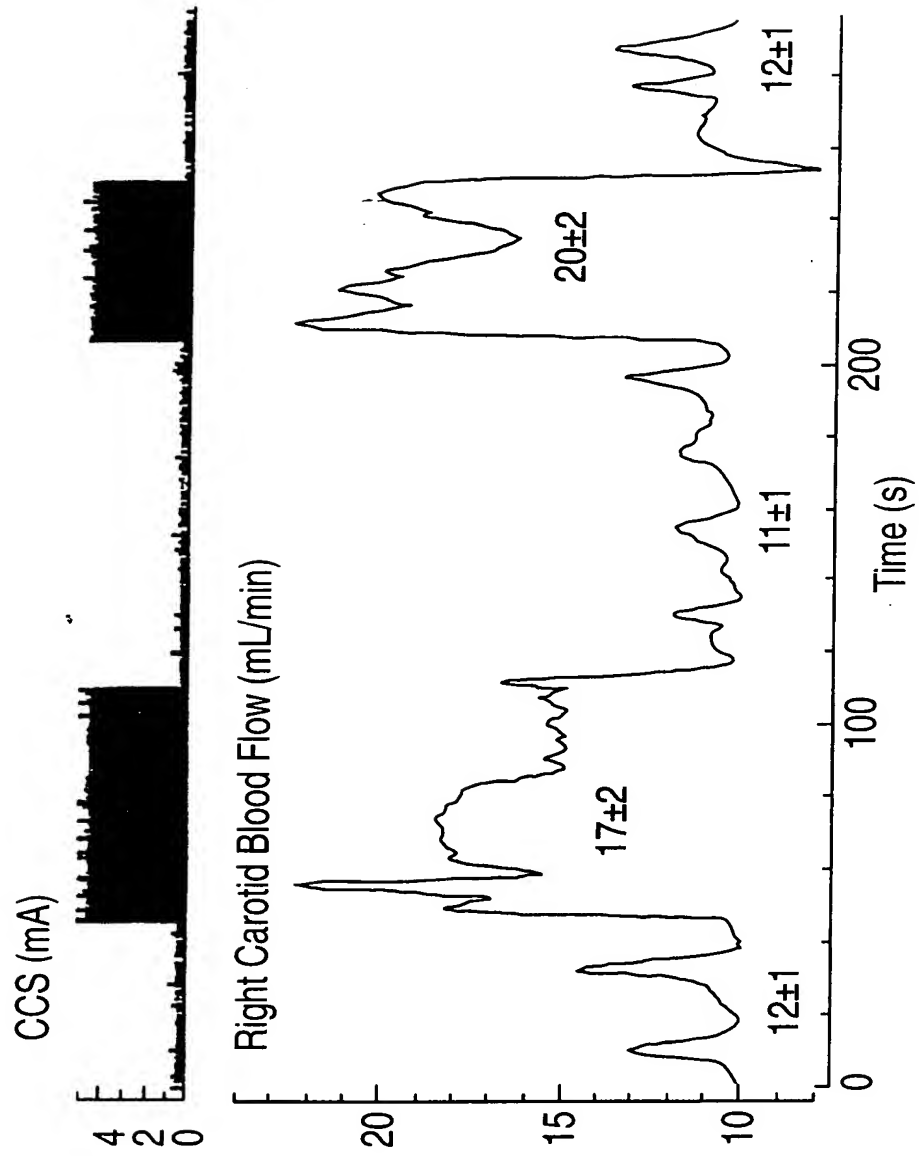

FIG. 19

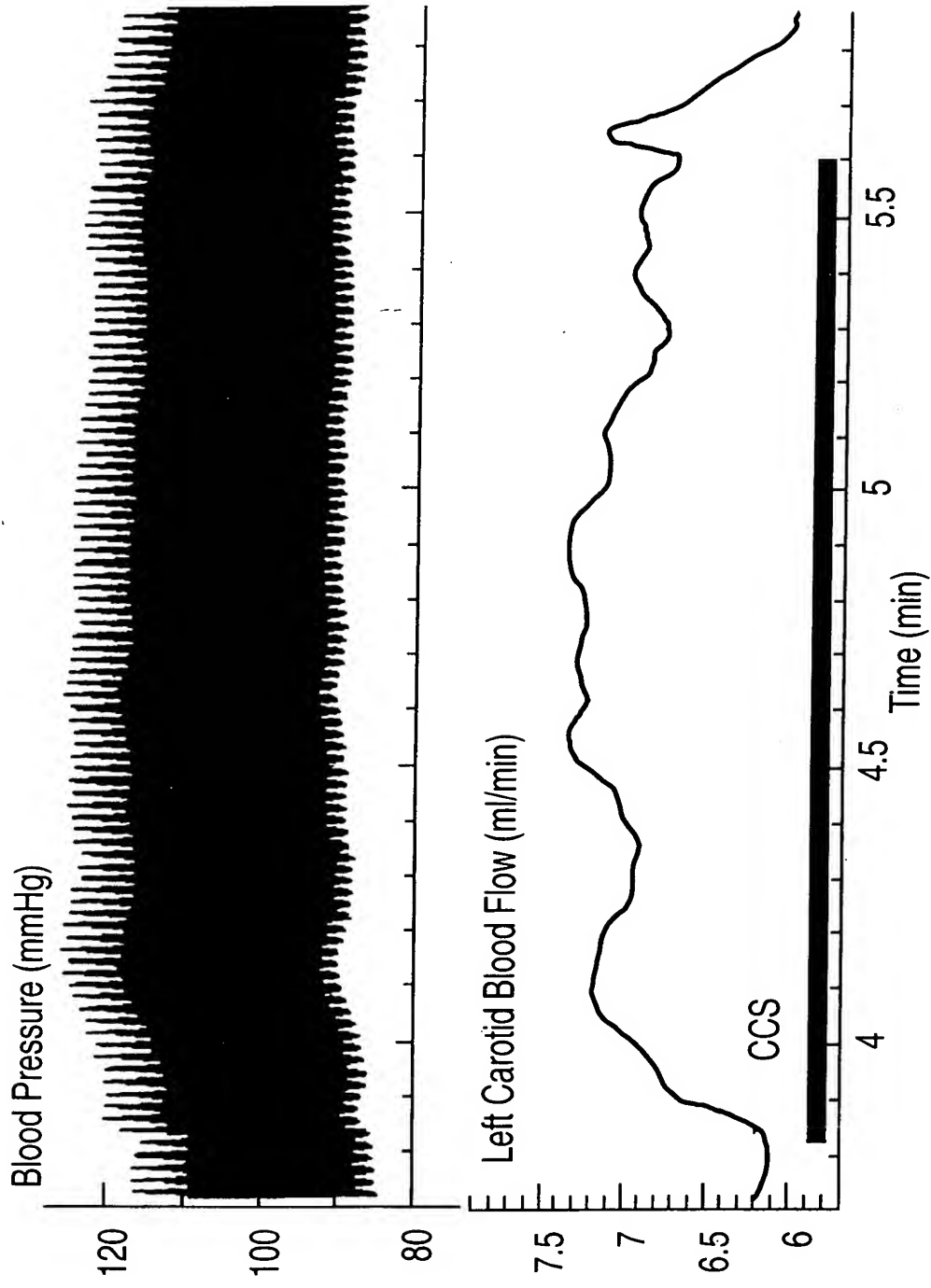

FIG. 20

Right Femoral Artery Blood Pressure (mmHg)



Left Carotid Blood Flow (ml/min)



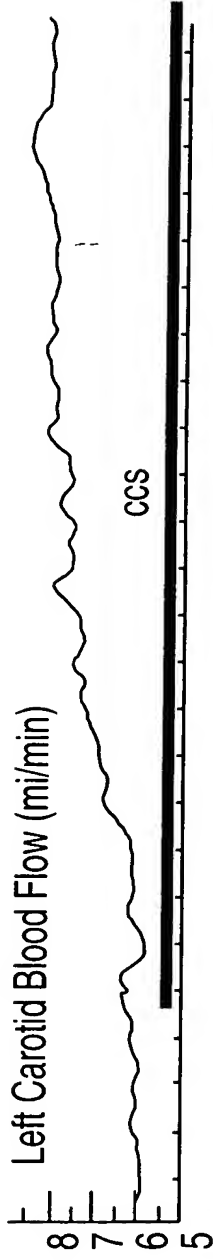

Local ECG

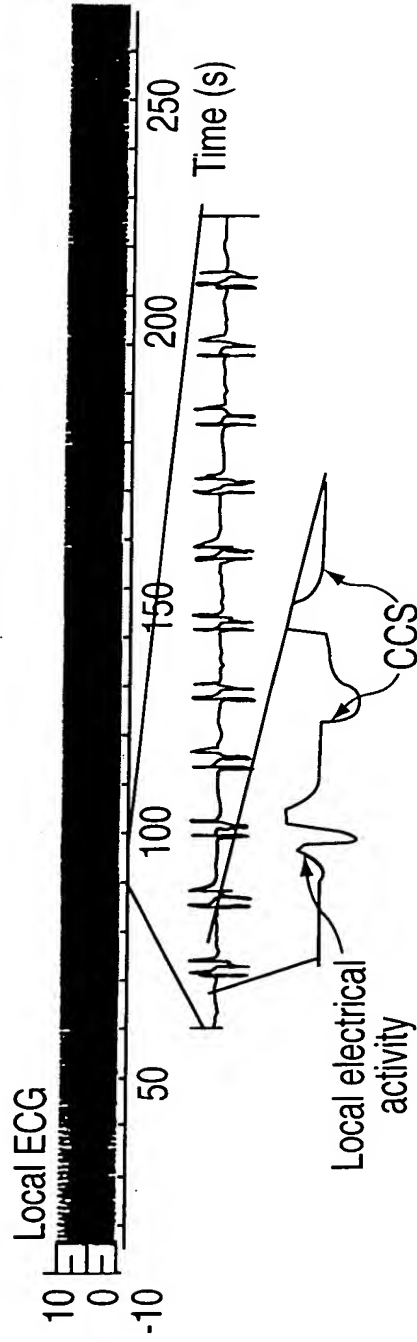

FIG. 21

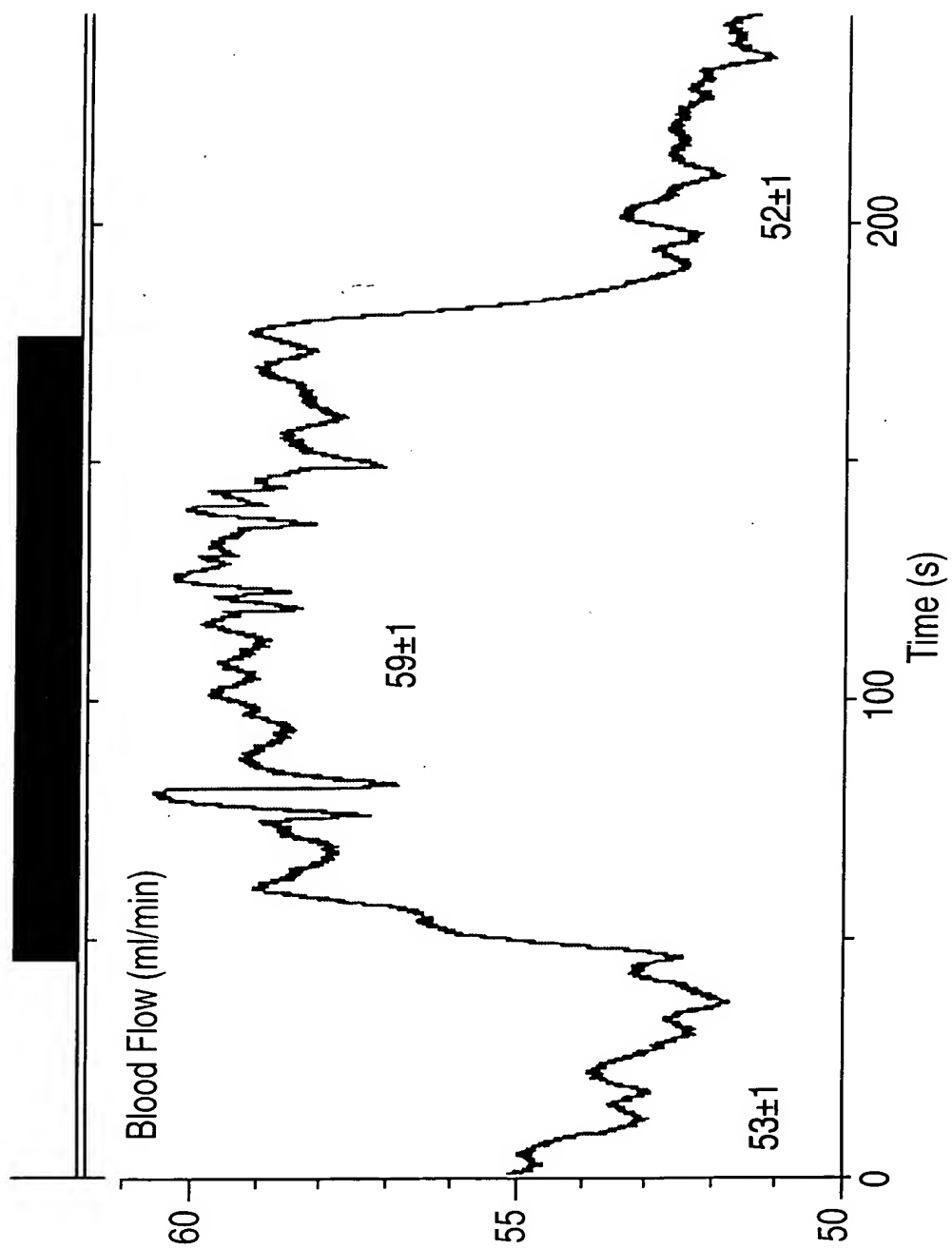

FIG. 22



RECEIVED

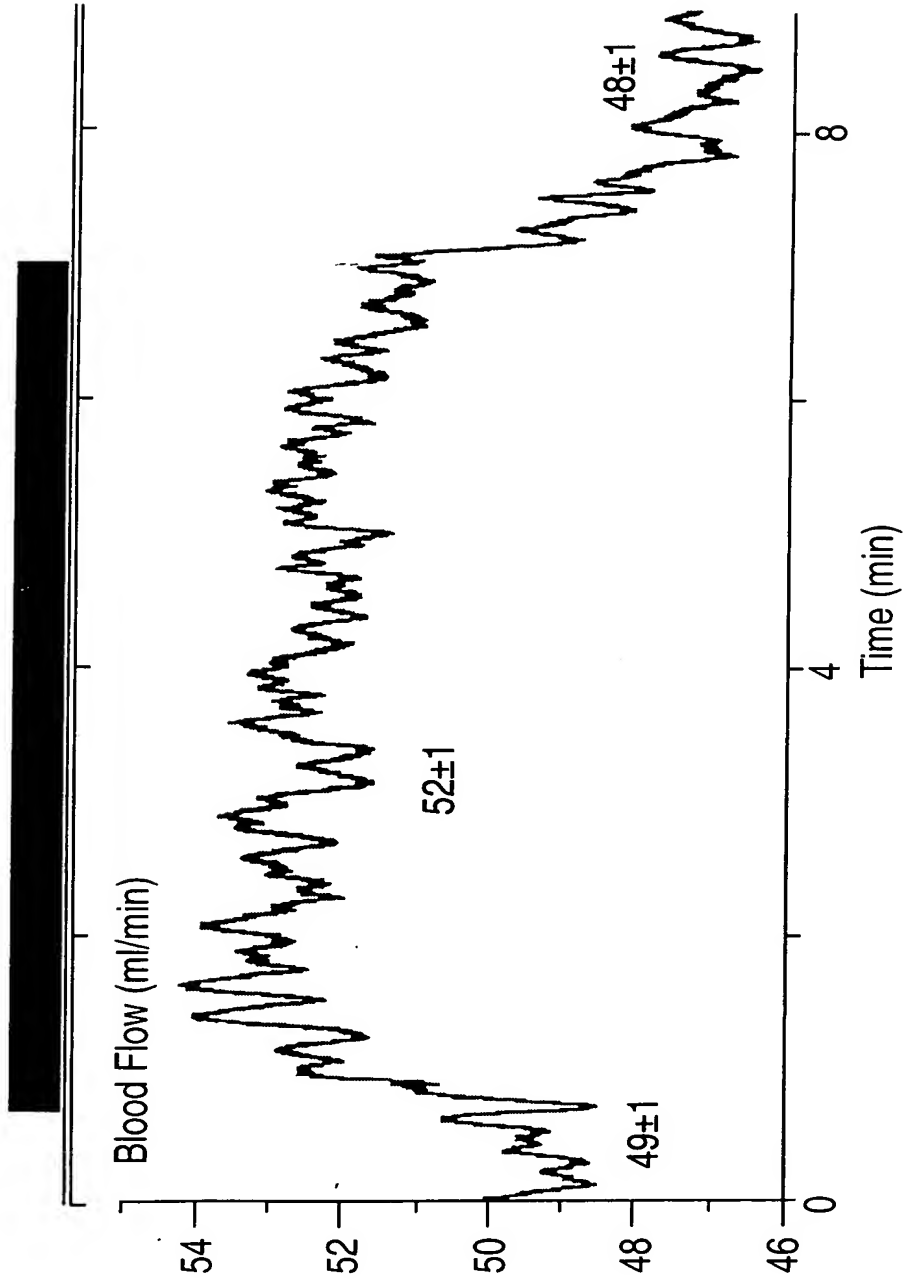

FIG. 23